World J Clin Cases 2022 July 26; 10(21): 7187-7619





#### **Contents**

Thrice Monthly Volume 10 Number 21 July 26, 2022

#### **OPINION REVIEW**

7187 Effects of glucocorticoids on leukocytes: Genomic and non-genomic mechanisms

Jia WY, Zhang JJ

#### **MINIREVIEWS**

7195 Apheresis: A cell-based therapeutic tool for the inflammatory bowel disease

Yasmin F, Najeeb H, Naeem U, Moeed A, Koritala T, Surani S

7209 Helicobacter pylori infection and small intestinal bacterial overgrowth-more than what meets the eye

Dharan M, Wozny D

7215 Anatomy of the anterolateral ligament of the knee joint

Park JG, Han SB, Rhim HC, Jeon OH, Jang KM

#### **ORIGINAL ARTICLE**

#### **Clinical and Translational Research**

7224 Molecular mechanisms of Biyu decoction as treatment for psoriasis: A network pharmacology and molecular docking study

Wang Z, Zhang HM, Guo YR, Li LL

7242 Expression of hepatocyte nuclear factor 4 alpha, wingless-related integration site, and β-catenin in clinical gastric cancer

Hu Q, Li LL, Peng Z, Yi P

#### **Case Control Study**

Improved Pittsburgh Sleep Quality Index scores on first postoperative night achieved by propofol 7256 anesthesia in patients undergoing ambulatory gynecologic surgery

Hu CH, Chou WY

Efficacy of Guhong injection versus Butylphthalide injection for mild ischemic stroke: A multicenter 7265 controlled study

Zhang WW, Xin J, Zhang GY, Zhai QJ, Zhang HM, Wu CS

#### **Retrospective Study**

7275 Clinical values of Barcelona Clinic Liver Cancer subgroup and up-to-7 criteria in intermediate stage hepatocellular carcinoma with transcatheter arterial chemoembolization

Lee SW, Peng YC, Lien HC, Ko CW, Tung CF, Chang CS

Intervention effect of encouraging mental and programmed nursing of patients in interventional operating 7285 room on their compliance and bad moods

Chi RB, Cai YY, Mao HP



#### Contents

#### Thrice Monthly Volume 10 Number 21 July 26, 2022

7293 Preoperative neoadjuvant chemotherapy in patients with breast cancer evaluated using strain ultrasonic elastography

Pan HY, Zhang Q, Wu WJ, Li X

7302 Risk factors for delayed intracranial hemorrhage secondary to ventriculoperitoneal shunt: A retrospective study

Chen JC, Duan SX, Xue ZB, Yang SY, Li Y, Lai RL, Tan DH

7314 Sequential treatment of severe pneumonia with respiratory failure and its influence on respiratory mechanical parameters and hemodynamics

Niu BY, Wang G, Li B, Zhen GS, Weng YB

7324 Effects of alendronate sodium combined with InterTan on osteoporotic femoral intertrochanteric fractures and fracture recurrence

Wang KM, Wei SP, Yin XY, Meng QJ, Kong YM

7333 Correlation of magnetic resonance imaging quantitative parameters and apparent diffusion coefficient value with pathological breast cancer

Wang Z, Ren GY, Yin Q, Wang Q

7341 Risk factors for delirium after surgery for craniocerebral injury in the neurosurgical intensive care unit

Chen RY, Zhong CH, Chen W, Lin M, Feng CF, Chen CN

#### **Observational Study**

7348 Effect of osteoarthritic knee flexion deformity correction by total knee arthroplasty on sagittal spinopelvic alignment in Indian population

Puthiyapura LK, Jain M, Tripathy SK, Puliappadamb HM

7356 Imaging characteristics of orbital peripheral nerve sheath tumors: Analysis of 34 cases

Dai M, Wang T, Wang JM, Fang LP, Zhao Y, Thakur A, Wang D

#### **Randomized Controlled Trial**

7365 Comparison of involved-field intensity-modulated radiotherapy combined with S-1 vs radiotherapy alone for elderly patients with esophageal cancer

Liu LH, Yan MH, Di YP, Fu ZG, Zhang XD, Li HQ

#### **Randomized Clinical Trial**

7376 Dexmededomidine in pediatric unilateral internal inguinal ring ligation

Liu G, Zhang L, Wang HS, Lin Y, Jin HQ, Wang XD, Qiao WN, Zhang YT, Sun JQ, Liu ZN

#### **META-ANALYSIS**

7386 Impact of cancer on mortality rates in patients with sepsis: A meta-analysis and meta-regression of current studies

II

Xiang MJ, Chen GL

#### **CASE REPORT**

Updated clinical and glycomic features of mannosyl-oligosaccharide glucosidase deficiency: Two case 7397

Abuduxikuer K, Wang L, Zou L, Cao CY, Yu L, Guo HM, Liang XM, Wang JS, Chen L

7409 Solitary necrotic nodules of the liver with "ring"-like calcification: A case report

Bao JP, Tian H, Wang HC, Wang CC, Li B

7415 Corticosteroid-induced bradycardia in multiple sclerosis and maturity-onset diabetes of the young due to hepatocyte nuclear factor 4-alpha mutation: A case report

Sohn SY, Kim SY, Joo IS

7422 Essential thrombocythemia with non-ST-segment elevation myocardial infarction as the first manifestation: A case report

Wang ZM, Chen WH, Wu YM, Wang LQ, Ye FL, Yin RL

7429 Extranasopharyngeal angiofibroma in children: A case report

Yan YY, Lai C, Wu L, Fu Y

7438 Deep Sylvian fissure meningiomas: A case report

Wang A, Zhang X, Sun KK, Li C, Song ZM, Sun T, Wang F

7445 Acute pulmonary embolism originating from upper limb venous thrombosis following breast cancer surgery: Two case reports

Duan Y, Wang GL, Guo X, Yang LL, Tian FG

7451 Managing spondylitis tuberculosis in a patient with underlying diabetes and hypothyroidism: A case report

Novita BD, Muliono AC, Wijaya S, Theodora I, Tjahjono Y, Supit VD, Willianto VM

7459 Ovarian mucinous tumor with mural nodules of anaplastic carcinoma: Three case reports

Wang XJ, Wang CY, Xi YF, Bu P, Wang P

7467 Transcatheter arterial infusion chemotherapy and embolization for primary lacrimal sac squamous cell carcinoma: A case report

Sun MH, Yi WD, Shen L, Zhou L, Lu JX

7474 Programmed cell death-1 inhibitor combination treatment for recurrent proficient mismatch repair/ miscrosatellite-stable type endometrial cancer: A case report

Zhai CY, Yin LX, Han WD

7483 Novel compound heterozygous mutation of SLC12A3 in Gitelman syndrome co-existent with hyperthyroidism: A case report and literature review

Qin YZ, Liu YM, Wang Y, You C, Li LN, Zhou XY, Lv WM, Hong SH, Xiao LX

7495 Successful treatment of hyperglycemia with liraglutide in a hospitalized 27-year-old patient with schizophrenia: A case report

Ш

Zhang L, Yu WJ, Zhu H, Li HF, Qiao J

#### Contents

#### Thrice Monthly Volume 10 Number 21 July 26, 2022

7502 Refractory lymphoma treated with chimeric antigen receptor T cells combined with programmed cell death-1 inhibitor: A case report

Zhang CJ, Zhang JY, Li LJ, Xu NW

7509 Median arcuate ligament syndrome with retroperitoneal haemorrhage: A case report Lu XC, Pei JG, Xie GH, Li YY, Han HM

7517 Novel frameshift mutation in the AHDC1 gene in a Chinese global developmental delay patient: A case

Lin SZ, Xie HY, Qu YL, Gao W, Wang WQ, Li JY, Feng XC, Jin CQ

- 7523 Selective nerve block for the treatment of neuralgia in Kummell's disease: A case report Zhang X, Li ZX, Yin LJ, Chen H
- 7531 Traditional Chinese medicine manipulative reduction combined with percutaneous vertebroplasty for treating type III Kummell's disease: A case report

Hao SS, Zhang RJ, Dong SL, Li HK, Liu S, Li RF, Ren HH, Zhang LY

7539 Differential diagnosis and treatment of foot drop caused by an extraneural ganglion cyst above the knee: A case report

Won KH, Kang EY

- 7545 Effect of hydrogen intervention on refractory wounds after radiotherapy: A case report Zhao PX, Luo RL, Dang Z, Wang YB, Zhang XJ, Liu ZY, Wen XH, Liu MY, Zhang MZ, Adzavon YM, Ma XM
- 7553 Chronic urticaria associated with lung adenocarcinoma – a paraneoplastic manifestation: A case report and literature review

Jiménez LF, Castellón EA, Marenco JD, Mejía JM, Rojas CA, Jiménez FT, Coronell L, Osorio-Llanes E, Mendoza-Torres E

- 7565 Spinal giant cell-rich osteosarcoma-diagnostic dilemma and treatment strategy: A case report Tseng CS, Wong CE, Huang CC, Hsu HH, Lee JS, Lee PH
- 7571 Primary clear cell sarcoma of soft tissue in the posterior cervical spine invading the medulla oblongata: A case report

Liu CC, Huang WP, Gao JB

7577 Pseudomonas aeruginosa-related effusive-constrictive pericarditis diagnosed with echocardiography: A case report

Chen JL, Mei DE, Yu CG, Zhao ZY

- 7585 Maternal peripartum bacteremia caused by intrauterine infection with Comamonas kerstersii: A case report Qu H, Zhao YH, Zhu WM, Liu L, Zhu M
- 7592 Considerations of single-lung ventilation in neonatal thoracoscopic surgery with cardiac arrest caused by bilateral pneumothorax: A case report

ΙX

Zhang X, Song HC, Wang KL, Ren YY

#### **Contents**

#### Thrice Monthly Volume 10 Number 21 July 26, 2022

7599 Rare primary rectal mucosa-associated lymphoid tissue lymphoma with curative resection by endoscopic submucosal dissection: A case report and review of literature

Tao Y, Nan Q, Lei Z, Miao YL, Niu JK

Differences in examination results of small anastomotic fistula after radical gastrectomy with afterward 7609 treatments: A case report

Lu CY, Liu YL, Liu KJ, Xu S, Yao HL, Li L, Guo ZS

#### **LETTER TO THE EDITOR**

7617 Baseline differences may impact on relationship between dietary tryptophan and risk of obesity and type 2 diabetes

Ren XH, Ye YW, He LP



Х

#### Contents

#### Thrice Monthly Volume 10 Number 21 July 26, 2022

#### **ABOUT COVER**

Editorial Board Member of World Journal of Clinical Cases, Rajesh Kumar Rajnish, MBBS, MS, Assistant Professor, Department of Orthopaedics, All India Institute of Medical Sciences, Bilaspur, Bilaspur 174001, Himachal Pradesh, India. duktiraj@gmail.com

#### **AIMS AND SCOPE**

The primary aim of World Journal of Clinical Cases (WJCC, World J Clin Cases) is to provide scholars and readers from various fields of clinical medicine with a platform to publish high-quality clinical research articles and communicate their research findings online.

WJCC mainly publishes articles reporting research results and findings obtained in the field of clinical medicine and covering a wide range of topics, including case control studies, retrospective cohort studies, retrospective studies, clinical trials studies, observational studies, prospective studies, randomized controlled trials, randomized clinical trials, systematic reviews, meta-analysis, and case reports.

#### INDEXING/ABSTRACTING

The WICC is now abstracted and indexed in Science Citation Index Expanded (SCIE, also known as SciSearch®), Journal Citation Reports/Science Edition, Current Contents®/Clinical Medicine, PubMed, PubMed Central, Scopus, Reference Citation Analysis, China National Knowledge Infrastructure, China Science and Technology Journal Database, and Superstar Journals Database. The 2022 Edition of Journal Citation Reports® cites the 2021 impact factor (IF) for WJCC as 1.534; IF without journal self cites: 1.491; 5-year IF: 1.599; Journal Citation Indicator: 0.28; Ranking: 135 among 172 journals in medicine, general and internal; and Quartile category: Q4. The WJCC's CiteScore for 2021 is 1.2 and Scopus CiteScore rank 2021: General Medicine is 443/826.

#### **RESPONSIBLE EDITORS FOR THIS ISSUE**

Production Editor: Ying-Yi Yuan, Production Department Director: Xiang Li; Editorial Office Director: Jin-Lei Wang.

#### **NAME OF JOURNAL**

World Journal of Clinical Cases

ISSN 2307-8960 (online)

#### **LAUNCH DATE**

April 16, 2013

#### **FREQUENCY**

Thrice Monthly

#### **EDITORS-IN-CHIEF**

Bao-Gan Peng, Jerzy Tadeusz Chudek, George Kontogeorgos, Maurizio Serati, Ja Hveon Ku

#### **EDITORIAL BOARD MEMBERS**

https://www.wjgnet.com/2307-8960/editorialboard.htm

#### **PUBLICATION DATE**

July 26, 2022

#### **COPYRIGHT**

© 2022 Baishideng Publishing Group Inc

#### **INSTRUCTIONS TO AUTHORS**

https://www.wjgnet.com/bpg/gerinfo/204

#### **GUIDELINES FOR ETHICS DOCUMENTS**

https://www.wjgnet.com/bpg/GerInfo/287

#### **GUIDELINES FOR NON-NATIVE SPEAKERS OF ENGLISH**

https://www.wjgnet.com/bpg/gerinfo/240

#### **PUBLICATION ETHICS**

https://www.wjgnet.com/bpg/GerInfo/288

#### **PUBLICATION MISCONDUCT**

https://www.wignet.com/bpg/gerinfo/208

#### ARTICLE PROCESSING CHARGE

https://www.wignet.com/bpg/gerinfo/242

#### STEPS FOR SUBMITTING MANUSCRIPTS

https://www.wjgnet.com/bpg/GerInfo/239

#### **ONLINE SUBMISSION**

https://www.f6publishing.com

© 2022 Baishideng Publishing Group Inc. All rights reserved. 7041 Koll Center Parkway, Suite 160, Pleasanton, CA 94566, USA E-mail: bpgoffice@wjgnet.com https://www.wjgnet.com

ΧI



WJCC https://www.wjgnet.com

Submit a Manuscript: https://www.f6publishing.com

World J Clin Cases 2022 July 26; 10(21): 7451-7458

DOI: 10.12998/wjcc.v10.i21.7451

ISSN 2307-8960 (online)

CASE REPORT

## Managing spondylitis tuberculosis in a patient with underlying diabetes and hypothyroidism: A case report

Bernadette Dian Novita, Ari Christy Muliono, Sumi Wijaya, Imelda Theodora, Yudy Tjahjono, Vincentius Diamantino Supit, Vincentius Michael Willianto

Specialty type: Infectious diseases

#### Provenance and peer review:

Unsolicited article; Externally peer reviewed.

Peer-review model: Single blind

#### Peer-review report's scientific quality classification

Grade A (Excellent): 0 Grade B (Very good): 0 Grade C (Good): C, C Grade D (Fair): 0 Grade E (Poor): 0

P-Reviewer: Belosludtseva NV, Russia; Tuan Ismail TS, Malaysia

Received: October 31, 2021 Peer-review started: October 31,

2021

First decision: December 27, 2021 Revised: December 29, 2021 Accepted: June 15, 2022 Article in press: June 15, 2022 Published online: July 26, 2022



Bernadette Dian Novita, Department of Pharmacology and Therapy, Faculty of Medicine, Widya Mandala Surabaya Catholic University, Surabaya 60113, East Java, Indonesia

Ari Christy Muliono, Department of Internal Medicine, Faculty of Medicine, Widya Mandala Surabaya Catholic University, Surabaya 60113, Indonesia

Ari Christy Muliono, Department of Internal Medicine, Premier Surabaya Hospital, Surabaya 60111, Indonesia

Ari Christy Muliono, Department of Internal Medicine, Gotong Royong Surabaya Hospital, Surabaya 60110, Indonesia

Sumi Wijaya, Yudy Tjahjono, Faculty of Pharmacy, Widya Mandala Surabaya Catholic University, Surabaya 60113, Indonesia

Imelda Theodora, Department of Pathology Anatomy, Faculty of Medicine, Widya Mandala Surabaya Catholic University, Surabaya 60113, Indonesia

Vincentius Diamantino Supit, Department of Emergency Medicine, Gotong Royong Surabaya Hospital, Surabaya 60110, Indonesia

Vincentius Michael Willianto, Department of General Medicine, Faculty of Medicine, Widya Mandala Surabaya Catholic University, Surabaya 60113, Indonesia

Corresponding author: Bernadette Dian Novita, MD, MSc, PhD, Senior Lecturer, Department of Pharmacology and Therapy, Faculty of Medicine, Widya Mandala Surabaya Catholic University, Raya Kalisari Selatan No.1 Pakuwon City, Surabaya 60113, East Java, Indonesia. novita@ukwms.ac.id

#### **Abstract**

#### **BACKGROUND**

Tuberculosis (TB) remains one of the highest Asia's health problems. Spondylitis TB in diabetes mellitus (DM) and hypothyroidism patients is a rare case of extrapulmonary tuberculosis. However, there is a lack of therapeutic guidelines to treat spondylitis TB, particularly with type 2 DM (T2DM) and hypothyroidism as comorbidities. Here we present a case of spondylitis TB with T2DM and hypothyroidism in a relatively young patient and its therapeutic procedure.

CASE SUMMARY

7451

We report the case of a 35-year-old male patient from Surabaya, Indonesia. Based on anamnesis, physical examination, and magnetic resonance imaging, the patient has been categorized in stage II of spondylitis TB with grade 1 paraplegia. Surprisingly, the patient also had a high HbA1c level, high thyroid stimulating hormone, and low free T4 (FT4), which indicated T2DM and hypothyroidism. A granulomatous process was observed in the histopathological section. The antituberculosis drugs isoniazid and rifampicin were given. In addition, insulin, empagliflozin, and linagliptin were given to control hyperglycemia conditions, and also levothyroxine to control hypothyroidism.

#### **CONCLUSION**

The outcome was satisfactory. The patient was able to do daily activities without pain and maintained normal glycemic and thyroid levels. For such cases, we recommend the treatment of spondylitis TB by spinal surgery, together with T2DM and hypothyroidism therapies, to improve the patients' condition. Prompt early and non-invasive diagnoses and therapy are necessary.

Key Words: Spondylitis tuberculosis; Type 2 diabetes mellitus; Hypothyroidism; Case report

©The Author(s) 2022. Published by Baishideng Publishing Group Inc. All rights reserved.

Core Tip: Mycobacterium tuberculosis is an infectious pathogen that causes pulmonary and extrapulmonary tuberculosis. We herein present a case of spondylitis tuberculosis in a 35-year-old patient with diabetes mellitus and hypothyroidism that had just known when the patient was hospitalized. Mycobacterium tuberculosis was isolated from both the capsule and pus of the surgically excised abscess in the spinal cord at T9-10 levels. This case highlights the ultimate importance to do prompt early and noninvasive diagnoses and therapy in extrapulmonary tuberculosis.

Citation: Novita BD, Muliono AC, Wijaya S, Theodora I, Tjahjono Y, Supit VD, Willianto VM. Managing spondylitis tuberculosis in a patient with underlying diabetes and hypothyroidism: A case report. World J Clin Cases 2022; 10(21): 7451-7458

**URL:** https://www.wjgnet.com/2307-8960/full/v10/i21/7451.htm

**DOI:** https://dx.doi.org/10.12998/wjcc.v10.i21.7451

#### INTRODUCTION

Tuberculosis (TB) remains one of the highest Indonesia's health problems. In 2016, the incidence of TB in Indonesia reached 647/100000 population, which rose almost two times from the previous year[1]. Mycobacterium tuberculosis (Mtb) may lead to untoward consequences of excessive inflammatory reaction and result in severe tissue damage[2]. Pott disease, also known as spondylitis TB, is an example of extrapulmonary tuberculosis (EPTB) manifestation that was first described by Percival Pott in 1775 [3]. The EPTB incidence rate in Indonesia reaches 1%-5% of the worldwide TB cases[4].

Spondylitis TB represents bone destruction due to inflammatory reaction against Mtb and usually presents in patients affected by predisposing immunosuppressive conditions[5]. Diabetes mellitus (DM) is one of the most common premorbid to spondylitis TB due to chronic hyperglycemia that is related to dysfunction of the immune response. Most of spondylitis TB cases in patients with DM relate to diabetic foot with mycobacterial infection and psoas abscess formation[6,7]. The advanced stage of spondylitis TB relates to deformity and neurological deficit and this condition becomes a burden to the patient. Therefore, early detection, early treatment, and risk factor control of the disease give a better prognosis for the patient[8].

Back pain and limb weakness are the most clinical symptoms of spondylitis TB. Laurence Le Page and coworkers found that back pain was the most common symptom (95% of cases) and neurological symptoms were present in 74% of cases[9]. Suzaan Marais and coworkers found that lower limb weakness was the most frequent symptom in patients. Fever is rarely occurring in spondylitis TB, unlike pyogenic spondylitis that has high fever symptom[10]. Kyphosis and spinal cord compressions are the most common complications of spondylitis TB. However, there is a lack of therapeutic guidelines to treat spondylitis TB, particularly with type 2 DM (T2DM) and hypothyroidism as comorbidities. Here we present a case of spondylitis TB in a relatively young male patient (35 years old) with T2DM and hypothyroidism and its therapeutic procedure. We demonstrated that the immediate treatment of this patient according to the WHO consolidated guidelines on extrapulmonary tuberculosis (EPTB), in conjunction with spinal surgery, followed by subsequent hypothyroidism treatment and diabetes treatment, could successfully improve the patient's condition.

#### CASE PRESENTATION

#### Chief complaints

A 35-year-old Asian male patient from Surabaya, Indonesia presented to the Emergency Medicine Department of the hospital complaining of worsening low back pain, urinary retention, limb paraparesis, and paresthesia.

#### History of present illness

Limb paresthesia got worse around a week before being hospitalized. The patient did not have episodes of fever, and he maintained good physical well-being in terms of appetite and weight.

#### History of past illness

The patient had a history of T2DM around 2 years. He did not have any past history of chronic productive cough, pulmonary tuberculosis, or any contact with another TB patient.

#### Personal and family history

The patient was a heavy smoker.

#### Physical examination

In the physical examination, the patient showed a kyphotic posture and normal vital signs. The neurological examination showed significant impairment of motoric quality, paresthesia at T6-7 levels, pressure pain at T5-7 levels, and restriction of cervical movement.

#### Laboratory examinations

Laboratory investigations showed that in this case, the infection was related with a predominant higher neutrophil count and mild normochromic normocytic anemia (Table 1).

#### Imaging examinations

The lungs were clear, with no masses, granulomas, nodules, consolidation, or collapse visible (Figure 1A). However, magnetic resonance imaging (MRI) of the spine showed a kyphotic thoracic curve, vertebral body destruction at C6, bulging abscess at T9-10, paravertebral abscess formation at L3-4, and abscess extension to the anterior spinal canal (Figure 1B). After spinal surgery, T9-10 remained kyphotic with no bone oedema (Figure 2).

#### Microbiological identification of the causative agent

To identify the etiological factor for the patient's spinal abscess, histopathology examination and direct smear were done, which showed positive results for TB. The bacteria were sensitive to rifampicin (RIF) and isoniazid (INH).

#### FINAL DIAGNOSIS

The final diagnosis of the presented case was spondylitis TB with T2DM and hypothyroidism.

#### TREATMENT

On admission, the antituberculosis drugs isoniazid INH 5 mg/kg body weight (BW) and RIF 10 mg/kg BW were given daily. In addition, 20 mg/kg BW of ethambutol and pyrazinamide were given three times a week, according to the WHO category I standardized "9-mo therapy" for EPTB. The patient underwent spinal surgery on December 14, 2020 (Figure 2). To lessen the pain, 25 mg of Lyrica (pregabalin) and amitriptyline, and intravenous injection of 1 g metamizole were given after spinal surgery. In this case, corticosteroid could not be used due to very high plasma glucose levels. To treat the hypothyroidism, 50 mcg of Euthyrox (levothyroxine) was given. Six months after spinal surgery, the patient did not feel any pain, and his condition was improved. Therefore, the patient was given only amitriptyline and antituberculosis drugs with additional diabetes treatment for the following 3 mo. To control the diabetes, Novo (rapid acting insulin) 8 IU three times a day and Tresiba (long-acting insulin) 14 mg IU once daily were given. Besides, Trajenta (linagliptin) 5 mg and Jardiance (empagliflozin) 25 mg were given daily.

Table 1 Laboratory examinations						
Parameter	Day 0 (patient admission)	Day 5 post admission (several hours before spinal surgery)	Day 8 post admission (day 3 after spinal surgery)	6 mo after spinal surgery	Reference	Unit
Leukocytes	15.300	10.600	12.000	6.390	3.600 -10.600	X cells/μL
Neutrophils	7.840	8.000	7.580	5.900 ↓	5.000-7.500	X cells/μL
Lymphocytes	8.34	7.68	8.25	19.2	18 - 42	%
Monocytes	10.3	9.09	9.55	12.4	2 - 11	%
Eosinophils	2.54	2.78	5.49	7.62	0 - 3	%
Basophils	0.75	0.33	1.26	1.76	0 - 2	%
Hemoglobin	10.9	9.3	10.4	10.8	13.0 -18.0	g/dL
MCV	81.5	80,8	82.3	80.5	80 - 100	fL
Thrombocytes	365.000	329.000	297.000	258.000	150.000 - 450.000	/μL
MPV	7.03	6.9	6.89	6.82	6.5-12.0	fL
Hs-CRP	47.9	NT	NT	NT	0.3-10.0	mg/L
TSH	5.6781	NT	NT	2.6491 ↓	0.35 - 4.94	uIU/mL
$FT_4$	0.84	NT	NT	1.00 ↑	0.70 - 1.48	ng/dL
Lumbar biopsy(microscopical examination)		Granulomatous process was observed, consistent with tuberculous infection				
Postprandial plasma glucose	473	345	NT	186 ↓	120-200	mg/dL
Pre-prandial plasma glucose	199	186	NT	NT	70-140	mg/dL

MCV: Mean corpuscular volume; MPV: Mean platelet volume; hs-CRP: High sensitivity C reactive protein; TSH: Thyroid Stimulating hormone; FT4: Free T4; HbA1c: Hemoglobin A1c; Gene expert: Rapid nucleic acid diagnostic for tuberculosis drug resistance; †: Significant increase; ‡: Significant decrease, compared with day 0.

NT

6.6 1

< 6.0

#### **OUTCOME AND FOLLOW-UP**

NT

Rifampicin sensitive

The overall results were satisfactory. The patient's condition was significantly improved until now, with no sign of EPTB. The patient was able to do daily activities without pain and maintained normal glycemic and thyroid levels.

#### DISCUSSION

The patient presented herein was relatively young (35 years old), with no history of chronic productive cough, pulmonary TB, or any contact with TB patients. To our knowledge, this is a very rare case report of spondylitis TB in young adults who presented with T2DM and hypothyroidism as comorbidities. Maturity Onset Diabetes of The Young (MODY) was one of the possible cause. However, there was no data on homeostatic model assessment (HOMA)-A and HOMA-B. In this paper, we propose the therapeutical guidelines to treat spondylitis TB with T2DM and hypothyroidism as comorbidities. Insulin is still the golden standard for therapy of MODY. The combination of insulin, empagliflozin, and linagliptin showed successful outcome to control the patient's chronic hyperglycemia from HbA1c 9.9% at day 0 to 6.6% at 6 mo after surgery (Table 1). The treatment with levothyroxine also showed successful outcome in controlling hypothyroidism condition; as shown in Table 1, high thyroid stimulating hormone (TSH) and low FT<sub>4</sub> level became normal.

Spondylitis TB is the most common and serious form of secondary hematogenous skeletal infection, originating from the primary site of infection, most commonly the lungs. In accordance to the MRI results (Figure 1B), spondylitis TB commonly involves lower thoracic spine (40-50%), followed by lumbar spine (35%-45%) and cervical spine (10%)[6]. Mtb bacteria could reach the spine by hemato-

Drug sensitivity

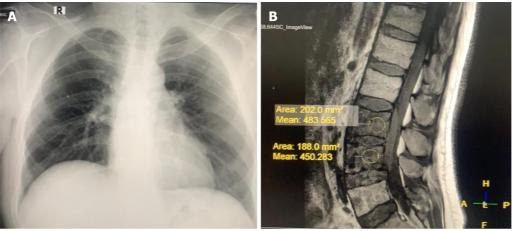

DOI: 10.12998/wjcc.v10.i21.7451 Copyright ©The Author(s) 2022.

Figure 1 Computed tomography imaging. A: Chest radiograph of the patient. The lungs were clear, with no masses, granulomas, nodules, consolidation, or collapse visible; B: Magnetic resonance imaging (MRI) of the spine showed a kyphotic thoracic curve, vertebral body destruction at C6, bulging abscess at T9-10, paravertebral abscess formation at L3-4, and abscess extension to the anterior spinal canal.

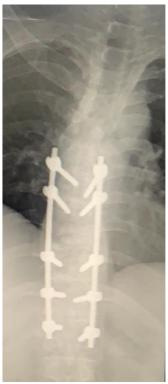

**DOI:** 10.12998/wjcc.v10.i21.7451 **Copyright** ©The Author(s) 2022.

Figure 2 Magnetic resonance imaging of the thoracolumbar spine (longitudinal view) after spinal surgery. After decompression laminectomy, T9-10 remained kyphotic with no bone oedema.

genous spread, so the vertebral bodies are usually affected first. The bacteria stimulated our immune response and infected our inflammatory cells, subsequently forming granuloma[11].

Spinal TB is initially apparent in the anterior inferior portion of the vertebral body. In the early stage of spondylitis TB, the disc space is preserved because of the lack of proteolytic enzyme[12]. Later on, it spreads into the central part of the body or disc. The infection causes pain and bone destruction, making the vertebral bodies collapsed, leading to kyphosis deformity. The kyphosis deformity could manifest as various types, such as knuckle deformity (single vertebra collapse), gibbus deformity (collapse of two or three vertebrae), or global rounded kyphosis (involvement of multiple adjacent vertebrae)[13]. The infection can spread to anterior and posterior longitudinal ligaments to the adjacent levels[11].

Sometimes, nerve roots may be compressed, causing neurologic pain along the roots. Neurological deficit can occur in early active disease due to spinal cord or cauda equina compression by inflammatory tissues, epidural abscess, protruded intervertebral disc, or spinal subluxation. In late-onset neurologic deficit, it occurs years after active TB infection, which is caused by severe kyphosis making chronic spinal cord or cauda equina compression[13]. Thus, surgery is required to achieve debridement and drainage of large cold abscesses, decompression of the spinal cord and neural structures, prevention of instability, and correction or prevention of deformity.

The risk factors for spondylitis TB vary widely. The incidence of spondylitis TB is higher in endemic areas and environments that support the spread of Mtb. The incidence also increases in populations experiencing malnutrition, dense and slum areas, low levels of education, and poor sanitation. This condition is common in developing countries[14]. The prevalence of spondylitis TB increases in patients with certain conditions and comorbidities, such as pulmonary TB, previous history of TB infection, history of long-term glucocorticoid treatment, DM comorbidity, chronic kidney disease, and human immunodeficiency virus infection. Men are also included in the population at risk for spinal TB, and this may be due to occupational and lifestyle factors[13,15,16].

T2DM is a comorbidity that can both accelerate TB and complicate TB treatment [17]. Poor glycemic control could increase disease severity among TB patients. In EPTB, bone disease was the most common form found in patients with DM[18]. Hyperglycemia affects innate and adaptive immune responses against Mtb, through impairment of phagocytosis[19]. Chronic hyperglycemia causes enhanced production of sorbitol and fructose and activation of the polyol pathway, and increases the formation of AGEs and production of reactive oxygen species[20]. DM affects the production of interferon γ and interleukin (IL)-12, as well as the proliferation of T cells. Interferon works to initiate the process of killing bacteria by macrophages via nitric oxide. Decreased levels of IL-12 result in a lack of mobility of leukocytes (macrophages and T cells) in neutralizing infectious agents. Lymphocyte proliferation has a main role in activation of antigen presenting cells. Whenever lymphocytes are unable to form adequate antibodies against TB, Mtb applies its escape mechanism. Hyperglycemia is also related to humoral immune defects, deficiency of complement proteins C3, C4, and C1 inhibitors, and changes to antibody formation. Thus, hyperglycemia decreases the production of pro-inflammatory cytokines (IL-2, IL-8, and TNF). Therefore, the risk of EPTB amongst patients with DM is three time higher and the rate of antituberculosis failures is two times higher than those in the general population[17].

Thyroid dysfunction and DM are two of the most frequent chronic endocrine disorders with variable prevalence among different populations. It is well known that type 2 DM and hypothyroidism often tend to coexist. Subclinical hypothyroid frequently happens in DM (around 20%)[21]. Hypothyroid condition relates to poor glycemia index due to regulation of hepatic glucose and impaired glucose absorption. Moreover, hypothyroidism is also associated with multidrug resistant TB[22]; however, the mechanism remains unclear. The coexistence of hypothyroidism in a spondylitis TB patient presented in this manuscript could be induced by anti-tuberculosis drugs INH and RIF<sup>23</sup>. Poor glycemia index as a clinical manifestation of hypothyroidism could be another cause of ineffective tuberculosis therapy. Thus, treatment of hypothyroidism in patients with DM using levothyroxine is necessary. Beside levothyroxine, treatment of hypothyroidism with insulin could enhance the FT<sub>4</sub> concentration in blood, and modulate thyrotropin releasing hormone and TSH levels.

#### CONCLUSION

Taken together, spondylitis TB is the most common and serious form of secondary hematogenous skeletal TB. To our knowledge, this is the first case report of a spondylitis TB young man with T2DM and hypothyroidism as comorbidities in Surabaya, Indonesia. T2DM and hypothyroidism tend to coexist together. In addition, those comorbidities can both accelerate TB and complicate TB treatment. The treatment combination presented here with levothyroxine, insulin, empagliflozin, and linagliptin, in addition to spinal surgery, could improve the TB therapy. In this case, the usage of corticosteroid drugs was avoided due to very high plasma glucose levels. Early monitoring and intensive evaluation of patients with spondylitis TB, particularly those with diabetes and hyperthyroidism as comorbidities, are very pivotal to improve the therapy.

#### ACKNOWLEDGEMENTS

We would like to thank the patient who gave us permission to report this case, all doctors involved in this case, and Premier Hospital Surabaya that gave us data.

#### **FOOTNOTES**

Author contributions: Novita BD was responsible for the organization and coordination of the report; Muliono AC was the attending physician for the patient, and responsible for collecting and analyzing the data; Theodora I was



responsible for interpreting the diagnostic results; Wijaya S, Tjahjono Y, Supit VD, and Willianto VM were responsible for collecting and analyzing the data; all authors contributed to the writing of the final manuscript; all members of the Spondylitis Tuberculosis-Study Team contributed to the management or administration of the trial.

**Informed consent statement:** Informed consent was obtained from the patient for the publication of this case report.

**Conflict-of-interest statement:** All the authors report no relevant conflicts of interest for this article.

CARE Checklist (2016) statement: The authors have read the CARE Checklist (2016), and the manuscript was prepared and revised according to the CARE Checklist (2016).

**Open-Access:** This article is an open-access article that was selected by an in-house editor and fully peer-reviewed by external reviewers. It is distributed in accordance with the Creative Commons Attribution Non-Commercial (CC BY-NC 4.0) license, which permits others to distribute, remix, adapt, build upon this work non-commercially, and license their derivative works on different terms, provided the original work is properly cited and the use is noncommercial. See: https://creativecommons.org/Licenses/by-nc/4.0/

Country/Territory of origin: Indonesia

ORCID number: Bernadette Dian Novita 0000-0001-5624-7043; Ari Christy Muliono 0000-0002-6901-0288; Sumi Wijaya 0000-0003-1636-1890; Imelda Theodora 0000-0003-2453-8203; Yudy Tjahjono 0000-0003-0187-0270; Vincentius Diamantino Supit 0000-0001-6807-9833; Vincentius Michael Willianto 0000-0002-4917-4971.

Corresponding Author's Membership in Professional Societies: Faculty of Medicine, Widya Mandala Catholic University Surabaya.

S-Editor: Xing YX L-Editor: Wang TQ **P-Editor:** Xing YX

#### REFERENCES

- Depkes RI. InfoDatin Tuberculosis. Kementeri Kesehat RI. Published online 2018: 1-10.
- 2 Evans DJ. The use of adjunctive corticosteroids in the treatment of pericardial, pleural and meningeal tuberculosis: do they improve outcome? Respir Med 2008; 102: 793-800 [PMID: 18407484 DOI: 10.1016/j.rmed.2008.01.018]
- Whang PG, Grauer JN. Infections of the spine. In: AAOS Comprehensive Orthopaedic Review 2. Elsevier 2018; 1: 819-
- Saha I, Paul B. Private sector involvement envisaged in the National Strategic Plan for Tuberculosis Elimination 2017-2025: Can Tuberculosis Health Action Learning Initiative model act as a road map? Med J Armed Forces India 2019; 75: 25-27 [PMID: 30705474 DOI: 10.1016/j.mjafi.2018.12.009]
- Moon MS. Tuberculosis of spine: Current views in diagnosis and management. Asian Spine J 2014; 8: 97-111 [PMID: 24596613 DOI: 10.4184/asj.2014.8.1.97]
- Berbudi A, Rahmadika N, Tjahjadi AI, Ruslami R. Type 2 Diabetes and its Impact on the Immune System. Curr Diabetes Rev 2020; 16: 442-449 [PMID: 31657690 DOI: 10.2174/1573399815666191024085838]
- Moin Uddin M, Sultana N, Rehan R, Khan AA. Pott's Disease with Psoas Abscess in a Diabetic Patient: A Conservative Approach. Chattagram Maa-O-Shishu Hosp Med Coll J 2014; 13: 67-69
- Ayberk G, Özveren MF, Yıldırım T. Spinal gas accumulation causing lumbar discogenic disease: a case report. Acta Orthop Traumatol Turc 2015; 49: 103-105 [PMID: 25803262 DOI: 10.3944/AOTT.2015.2827]
- 9 Le Page L, Feydy A, Rillardon L, Dufour V, Le Hénanff A, Tubach F, Belmatoug N, Zarrouk V, Guigui P, Fantin B. Spinal tuberculosis: a longitudinal study with clinical, laboratory, and imaging outcomes. Semin Arthritis Rheum 2006; 36: 124-129 [PMID: 16884974 DOI: 10.1016/j.semarthrit.2006.04.007]
- Marais S, Roos I, Mitha A, Mabusha SJ, Patel V, Bhigjee AI. Spinal Tuberculosis: Clinicoradiological Findings in 274 Patients. Clin Infect Dis 2018; 67: 89-98 [PMID: 29340585 DOI: 10.1093/cid/ciy/020]
- Cheung WY, Luk KDK. Clinical and radiological outcomes after conservative treatment of TB spondylitis: is the 15 years' follow-up in the MRC study long enough? Eur Spine J 2013; 22: 594-602 [PMID: 22565800 DOI: 10.1007/s00586-012-2332-x]
- 12 Lee KY. Comparison of Pyogenic Spondylitis and Tuberculous Spondylitis. Asian Spine J 2014; 8: 216-223 [PMID: 24761207 DOI: 10.4184/asj.2014.8.2.216]
- 13 Rajasekaran S, Soundararajan DCR, Shetty AP, Kanna RM. Spinal Tuberculosis: Current Concepts. Glob Spine J 2018; 8: 96S-108S [PMID: 30574444 DOI: 10.1177/2192568218769053]
- 14 Ismiarto AF, Tiksnadi B, Soenggono A. Young to Middle-Aged Adults and Low Education: Risk Factors of Spondylitis Tuberculosis with Neurological Deficit and Deformity at Dr. Hasan Sadikin General Hospital. Althea Med J 2018; 5: 69-76
- Rajasekaran S, Kanna RM, Shetty AP. Pathophysiology and Treatment of Spinal Tuberculosis. JBJS Rev 2014; 2: e4 [PMID: 27490153 DOI: 10.2106/JBJS.RVW.M.00130]
- Ciang NC, Chan SCW, Lau CS, Chiu ETF, Chung HY. Risk of tuberculosis in patients with spondyloarthritis: data from a centralized electronic database in Hong Kong. BMC Musculoskelet Disord 2020; 21: 832 [PMID: 33302934 DOI: 10.1186/s12891-020-03855-5]



- 17 Han X, Wang Q, Wang Y. The impact of diabetes on tuberculosis treatment outcomes: evidence based on a cumulative meta-analysis. Int J Diabetes Dev Ctries 2016; 36: 490-507
- Mukarram Siddiqui A. Clinical Manifestations and Outcome of Tuberculosis in Diabetic Patients Admitted to King Abdulaziz University Hospital in Jeddah, Saudi Arabia. J Taibah Univ Med Sci4: 148-155
- Novita BD, Ali M, Pranoto A, Soediono EI, Mertaniasih NM. Metformin induced autophagy in diabetes mellitus -Tuberculosis co-infection patients: A case study. *Indian J Tuberc* 2019; **66**: 64-69 [PMID: 30797286 DOI: 10.1016/j.ijtb.2018.04.003]
- Davidson SM, Duchen MR. Effects of NO on mitochondrial function in cardiomyocytes: Pathophysiological relevance. Cardiovasc Res 2006; 71: 10-21 [PMID: 16515774 DOI: 10.1016/j.cardiores.2006.01.019]
- Biondi B, Kahaly GJ, Robertson RP. Thyroid Dysfunction and Diabetes Mellitus: Two Closely Associated Disorders. Endocr Rev 2019; 40: 789-824 [PMID: 30649221 DOI: 10.1210/er.2018-00163]
- Cheung YM, Van K, Lan L, Barmanray R, Qian SY, Shi WY, Wong JLA, Hamblin PS, Colman PG, Topliss DJ, Denholm JT, Grossmann M. Hypothyroidism associated with therapy for multi-drug-resistant tuberculosis in Australia. Intern Med J 2019; **49**: 364-372 [PMID: 30151969 DOI: 10.1111/imj.14085]
- Brunton L, Hilal-Dandan R, Kollman B. The Routledge Companion to Aesthetics. 13th ed. Routledge 2013

7458



### Published by Baishideng Publishing Group Inc

7041 Koll Center Parkway, Suite 160, Pleasanton, CA 94566, USA

**Telephone:** +1-925-3991568

E-mail: bpgoffice@wjgnet.com

Help Desk: https://www.f6publishing.com/helpdesk

https://www.wjgnet.com

